



Fibrodysplasia Ossificans Progressiva

Synonyms: Myositis Ossificans Progressiva, Progressive Ossifying Myositis, *ACVR1*-Related Fibrodysplasia Ossificans Progressiva

Lauren S Akesson, MBBS (Hons), PhD, FRACP, FRCPA¹ and Ravi Savarirayan, MBBS, MD, FRACP, ARCPA (Hon)²

Created: June 11, 2020; Revised: May 23, 2024.

Summary

Clinical characteristics

Fibrodysplasia ossificans progressiva (FOP) is characterized by congenital bilateral hallux valgus malformations and early-onset heterotopic ossification, which may be spontaneous or precipitated by trauma including intramuscular vaccinations. Painful, recurrent soft-tissue swellings (flare-ups) may precede localized heterotopic ossification. Heterotopic ossification can occur at any location, but typically affects regions in close proximity to the axial skeleton in the early/mild stages, before progressing to the appendicular skeleton. This can lead to restriction of movement as a result of ossification impacting joint mobility. Problems with swallowing and speaking can occur with ossification affecting the jaw, head, and neck, and restriction of the airway and breathing may lead to thoracic insufficiency syndrome.

Diagnosis/testing

The diagnosis of FOP is established in a proband with heterotopic ossification, hallux valgus malformations, and/or a heterozygous pathogenic variant in *ACVR1* identified by molecular genetic testing.

Management

Targeted therapy: Palovarotene to reduce new heterotopic ossification in adults and children (females age ≥ 8 years and males age ≥ 10 years) with FOP.

Supportive care: Avoid intramuscular injections and arterial punctures. Fall prevention using household safety measures and ambulatory devices; use of protective headgear to reduce sequelae of falls; prompt medical attention after a fall with consideration of prophylactic corticosteroid use; management by a dietician for those with feeding difficulties; preventative dental care with precautions to avoid injury; orthodontic treatment with a practitioner with experience in FOP; consultation with an expert anesthetist with experience in FOP prior to

Author Affiliations: 1 Royal Melbourne Hospital; University of Melbourne, Melbourne, Victoria, Australia; Email: lauren.akesson@unimelb.edu.au. 2 Victorian Clinical Genetics Services; Murdoch Children's Research Institute; University of Melbourne, Parkville, Victoria, Australia; Email: ravi.savarirayan@vcgs.org.au.

elective anesthesia; use of singing, swimming, incentive spirometry; positive pressure ventilation when indicated for mechanical respiratory difficulties including thoracic insufficiency syndrome; anti-inflammatory medications for flare-ups; consider corticosteroids for flare-ups of the submandibular region or jaw, major joints, after significant soft-tissue trauma, and for prophylaxis prior to dental and surgical procedures. Conservative management for scoliosis. Consider bisphosphonates for corticosteroid-induced osteopenia; fractures should be managed by an expert in FOP; hearing aids and appliances for conductive hearing impairment; encourage hydration and avoidance of high protein and high salt intake to prevent renal stones; occupational therapy; warm water hydrotherapy for mobility difficulties; lower extremity elevation, DVT prophylaxis, and supportive stockings while avoiding traumatic compression for lymphedema. Psychological support.

Surveillance: Annual clinical evaluation including evaluation for scoliosis with orthopedist or geneticist familiar with FOP; annual nutrition evaluation and examination for jaw ankylosis; baseline pulmonary function assessment, sleep assessment, and echocardiogram before age ten years followed by annual clinical evaluation of respiratory status; annual evaluation for fracture risk; audiology assessment every 12 to 24 months; annual assessment for signs and symptoms of nephrocalcinosis, gastrointestinal complications, and skin integrity; dental examinations every six months; Doppler ultrasound if DVT is suspected.

Agents/circumstances to avoid: Avoid procedures that predispose to soft-tissue injury, including intramuscular injections such as vaccinations, arterial punctures, dental procedures, procedures related to anesthesia, biopsies, removal of heterotopic bone, and all nonemergent surgical procedures. Avoid contact sports, overstretching of soft tissues, muscle fatigue, and passive range of motion. Avoid falls. In individuals with thoracic insufficiency syndrome, avoid supplemental oxygen, which can suppress respiratory drive.

Genetic counseling

FOP is inherited in an autosomal dominant manner. The majority of affected individuals represent simplex cases (i.e., a single occurrence in a family) resulting from a *de novo* *ACVR1* pathogenic variant. Rarely, an individual diagnosed with FOP has an affected parent. If a parent of the proband is affected and/or is known to have the pathogenic variant identified in the proband, the risk to sibs is 50%. Once the *ACVR1* pathogenic variant has been identified in an affected family member, prenatal testing for a pregnancy at increased risk and preimplantation genetic testing are possible.

Diagnosis

There are no formal diagnostic criteria for fibrodysplasia ossificans progressiva (FOP).

Suggestive Findings

FOP **should be suspected** in individuals with the following clinical and radiographic findings.

Clinical findings

- Congenital hallux valgus deformity that is most often bilateral
- Progressive heterotopic ossification (extraosseous bone formation) that may manifest as a palpable mass. Ossification is either spontaneous or in response to soft-tissue trauma, including iatrogenic trauma from vaccinations or surgical procedures.
- Painful, recurrent soft-tissue swellings (flare-ups) that may precede localized heterotopic ossification. This may occur in the form of scalp nodules in infancy, which may be an early or presenting feature.
- Limb reduction defects that may affect the fingers in atypical or nonclassic FOP and may be mistaken for a brachydactyly syndrome in individuals who have not yet developed heterotopic ossifications

Imaging findings (See Figure 1.)

- Prenatal ultrasound may identify a hallux valgus deformity as early as 23 weeks' gestation [Maftei et al 2015].
- Radiographs of the halluces demonstrate short, malformed first metatarsals and a single dysplastic phalanx.
- Radiographs of affected areas demonstrate heterotopic ossification (extraosseous bone formation).

Note: Individuals with suspected FOP should avoid biopsy, elective surgery, and immunizations until diagnosis is confirmed [Kaplan et al 2019].

Establishing the Diagnosis

The diagnosis of FOP **is established** in a proband with hallux valgus malformations, heterotopic ossification, and/or a heterozygous pathogenic (or likely pathogenic) variant in *ACVRI* identified by molecular genetic testing (see Table 1).

Note: (1) Per ACMG/AMP variant interpretation guidelines, the terms "pathogenic variant" and "likely pathogenic variant" are synonymous in a clinical setting, meaning that both are considered diagnostic and can be used for clinical decision making [Richards et al 2015]. Reference to "pathogenic variants" in this *GeneReview* is understood to include likely pathogenic variants. (2) Identification of a heterozygous *ACVRI* variant of uncertain significance does not establish or rule out the diagnosis.

Molecular genetic testing approaches can include a combination of **gene-targeted testing** (single-gene testing, multigene panel) and **comprehensive genomic testing** (exome sequencing, genome sequencing) depending on the phenotype.

Gene-targeted testing requires that the clinician determine which gene(s) are likely involved, whereas genomic testing does not. Individuals with the distinctive features described in Suggestive Findings are likely to be diagnosed using gene-targeted testing (see Option 1), whereas individuals in whom the diagnosis of FOP has not been considered are more likely to be diagnosed using genomic testing (see Option 2).

Option 1

When the phenotypic and radiographic findings suggest the diagnosis of FOP, molecular genetic testing approaches can include **single-gene testing** or use of a **multigene panel**:

- **Single-gene testing.** Sequence analysis of *ACVRI* to detect the most common pathogenic variant (c.617G>A; p.Arg206His) and other missense variants associated with FOP. Note: Since FOP occurs through a gain-of-function mechanism and large intragenic deletions or duplications have not been reported, testing for intragenic deletions or duplication is not indicated in individuals in whom a diagnosis of FOP is strongly suspected. Pathogenic loss of function variants in *ACVRI* such as nonsense, frameshift, and splice-site variants have not been described.
- **A skeletal dysplasia multigene panel** that includes *ACVRI* and other genes of interest (see Differential Diagnosis) may be considered to identify the genetic cause of the condition, compared to comprehensive genomic testing, while limiting identification of variants of uncertain significance and pathogenic variants in genes that do not explain the underlying phenotype. Note: (1) The genes included in the panel and the diagnostic sensitivity of the testing used for each gene vary by laboratory and are likely to change over time. (2) Some multigene panels may include genes not associated with the condition discussed in this *GeneReview*. (3) In some laboratories, panel options may include a custom laboratory-designed panel and/or custom phenotype-focused exome analysis that includes genes specified by the clinician. (4) Methods used in a panel may include sequence analysis, deletion/duplication analysis, and/or other non-sequencing-based tests.

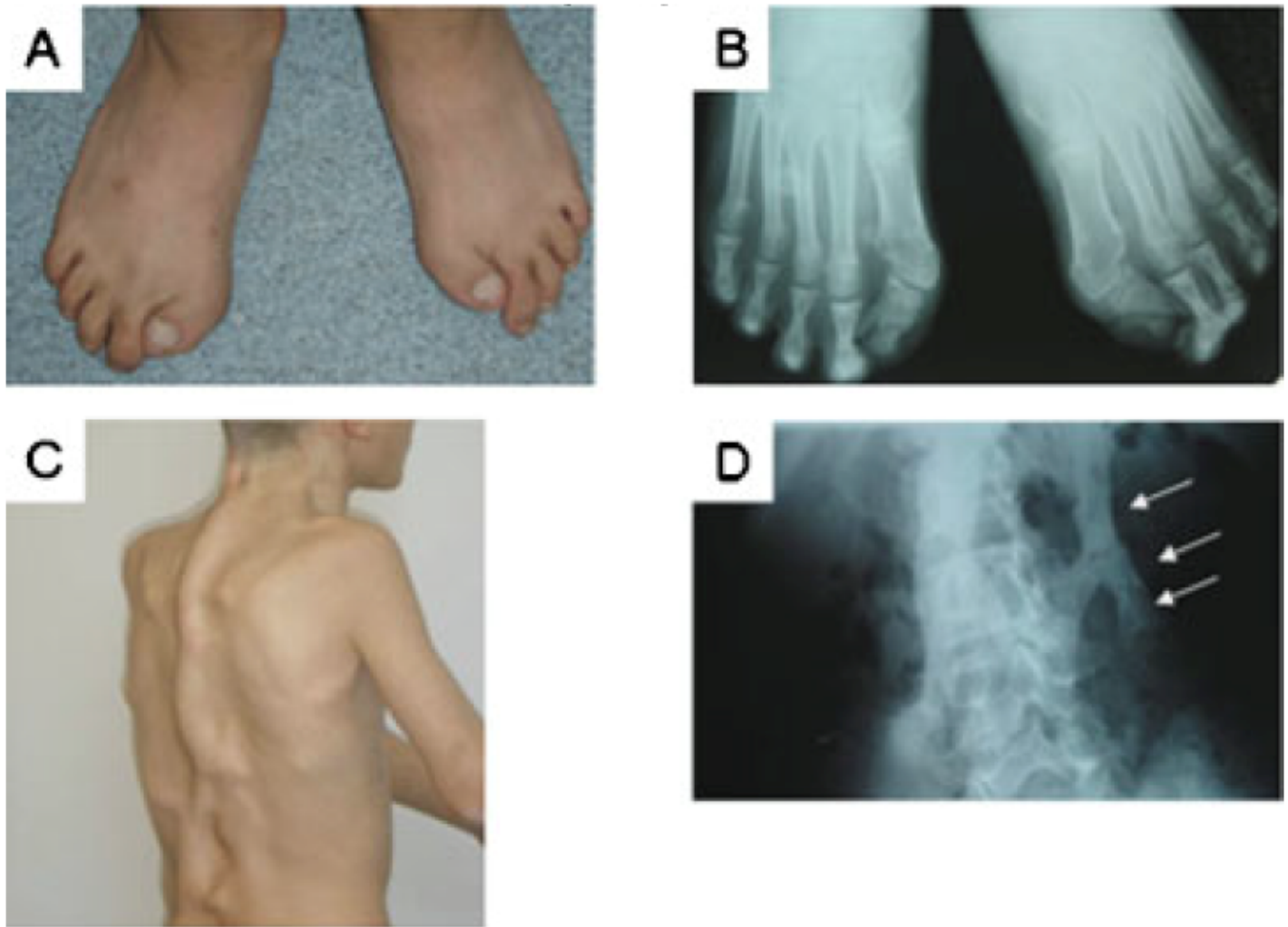

Figure 1. Characteristic features of FOP. A photograph (A) and radiograph (B) of the feet in an affected boy age 15 years with classic FOP show short, malformed halluces with a single, dysplastic phalanx in each great toe. A photograph of his back (C) and a radiograph of his lumbar spine (D) reveal confluent areas (plates) of heterotopic bone (D, arrows).

Reproduced with permission from Kaplan et al [2009]

For an introduction to multigene panels click [here](#). More detailed information for clinicians ordering genetic tests can be found [here](#).

Option 2

When the diagnosis of FOP has not been considered, including in individuals with atypical phenotypic features and/or the absence of congenital hallux malformation, **comprehensive genomic testing** (which does not require the clinician to determine which gene[s] are likely involved) may be the best option. **Exome sequencing** is most commonly used; **genome sequencing** is an increasingly used alternative.

For an introduction to comprehensive genomic testing click [here](#). More detailed information for clinicians ordering genomic testing can be found [here](#).

Table 1. Molecular Genetic Testing Used in Fibrodysplasia Ossificans Progressiva

Gene ¹	Method	Proportion of Pathogenic Variants ² Identified by Method
ACVRI	Sequence analysis ³	100% ⁴
	Gene-targeted deletion/duplication analysis ⁵	None reported

1. See Table A. Genes and Databases for chromosome locus and protein.

2. See Molecular Genetics for information on variants detected in this gene.

3. Sequence analysis detects variants that are benign, likely benign, of uncertain significance, likely pathogenic, or pathogenic. Variants may include missense, nonsense, and splice site variants and small intragenic deletions/insertions; typically, exon or whole-gene deletions/duplications are not detected. For issues to consider in interpretation of sequence analysis results, click [here](#).

4. The pathogenic variant c.617G>A (p.Arg206His) has been identified in more than 97% of affected individuals. All additional pathogenic variants have been located in the glycine-serine(GS)-rich domain or the protein kinase domain [Shore et al 2006a, Zhang et al 2013].

5. Gene-targeted deletion/duplication analysis detects intragenic deletions or duplications. Methods used may include a range of techniques such as quantitative PCR, long-range PCR, multiplex ligation-dependent probe amplification (MLPA), and a gene-targeted microarray designed to detect single-exon deletions or duplications.

Clinical Characteristics

Clinical Description

Fibrodysplasia ossificans progressiva (FOP) is characterized by congenital bilateral hallux valgus malformations and early-onset heterotopic ossification, which may be spontaneous or precipitated by trauma, including intramuscular vaccinations [Pignolo et al 2016].

To date, more than 800 individuals with more than 20 pathogenic variants in *ACVRI* have been reported (overview in Kaplan et al [2019]). The following description of the phenotypic features associated with this condition is based on these reports and reports of classic FOP phenotype in individuals who did not have molecular genetic testing.

Table 2. Select Features of Fibrodysplasia Ossificans Progressiva

Feature	% of Persons w/Feature ¹	Comment
Bilateral congenital hallux valgus malformations	>97%	<ul style="list-style-type: none"> Hallux valgus, malformed 1st metatarsal, &/or monophalangism Often 1st clinical feature Present in 100% of persons w/common c.617G>A (p.Arg206His) variant & classic phenotype
Heterotopic ossification	~100%	<ul style="list-style-type: none"> Age dependent Episodic May be triggered by soft-tissue injury incl vaccinations ²
Inflammatory soft-tissue swellings	~100%	May be spontaneous or triggered by trauma
Scalp nodules	~40%	<ul style="list-style-type: none"> Localized manifestation of soft-tissue swelling May be an early or presenting feature when observed in neonatal period or infancy

Table 2. continued from previous page.

Feature		% of Persons w/Feature ¹	Comment
Other skeletal manifestations	Osteochondromas	~90%	Proximal medial tibia is most common site.
	Cervical spine fusions	~80%	Affecting C2 to C7
	Short broad femoral neck	~70%	
	Scoliosis	~65%	May be rapidly progressive
	Thumb malformations	~50%	
	Distal limb reduction defects	<3%	May be misdiagnosed as a brachydactyly syndrome

1. Kaplan et al [2009], Piram et al [2011], Kaplan et al [2019]

2. Shore & Kaplan [2008]

Hallux valgus malformation. Hallux valgus malformations are present from birth and may be identifiable on prenatal imaging [Maftei et al 2015]. The first metatarsal is short with a hallux valgus malformation and/or monophalangism with a single dysplastic phalanx (see Figure 1) [Towler et al 2020]. Additional hallux malformations can include a delta-shaped, dysplastic proximal phalanx. Hallux valgus malformations are most often bilateral but can be unilateral or absent in a minority of individuals with atypical FOP.

Heterotopic ossification

- Extraosseous bone formation (abnormal bone formation in soft connective tissues outside of the normal skeleton) may manifest as a palpable hard lump or mass. Onset of ossification in individuals with the most common pathogenic variant (c.617G>A [p.Arg206His]) is age one to ten years, while onset of heterotopic ossification may be later in some individuals with atypical FOP.
- Heterotopic ossification can be spontaneous or in response to soft-tissue trauma, including iatrogenic trauma from intramuscular vaccinations, falls, and surgical procedures. Painful, recurrent soft-tissue swelling may precede localized heterotopic ossification.
- Heterotopic ossification can occur at any location, typically affecting regions in close proximity to the axial skeleton in the early/mild stages, before progressing to the appendicular skeleton. This can lead to restriction of movement as a result of ossification affecting joint mobility. Ossification of the jaw, head, and neck can affect swallowing and speaking.
- Heterotopic ossification occurring in the thoracic region, submandibular region, throat, or other locations near the airway may impact the airway or respiratory function. In addition, costovertebral involvement, ossification of intercostal muscles, paravertebral muscles, and aponeuroses, as well as progressive spinal deformity with kyphoscoliosis may lead to **thoracic insufficiency syndrome**, the predominant cause of mortality. Pneumonia, hypoxemia, hypercarbia, pulmonary hypertension, and right-sided heart failure may occur in individuals with thoracic insufficiency syndrome.
- Heterotopic ossification may be misdiagnosed as tumors or isolated osteochondromas such as those seen in [hereditary multiple osteochondromas](#), especially if the hallux malformations are not recognized.

Soft-tissue swellings

- Soft-tissue swellings (flare-ups) may be spontaneous or follow an injury. They are characterized by painful swellings in soft connective tissue including skeletal muscles, tendons, ligaments, fascia, and aponeuroses. They may precede the development of localized heterotopic ossification.
- Scalp nodules occurring in neonates and infants have been described in 40% of individuals from a national disease registry [Piram et al 2011]. The nodules were large, firm, immobile, and tender, with rapid growth when they first appear. They generally regress spontaneously without treatment. The overlying skin was normal. Scalp nodules may be a localized manifestation of the soft-tissue swellings.

Additional skeletal malformations and manifestations variably seen:

- Variable **thumb malformations** may be present in some individuals, including hypoplasia and dysplastic phalanges.
- **Limb reduction defects** affecting the fingers may be seen in atypical FOP.
- **Cervical spine fusions** between C2 and C7 may be noted on cervical spine radiographs and may contribute to limitations in mobility as heterotopic ossification progresses. This occurs from intra-articular ankylosis of facet joints and early degenerative changes of the cervical spine.
- **Scoliosis** affects up to 65% of individuals, may be rapidly progressive as a result of paravertebral lesions, and may contribute to thoracic insufficiency syndrome.
- Pelvic radiographs may identify **congenital short broad femoral necks**, which rarely affect function.
- **Developmental hip dysplasia** is present in 60% of individuals with acute hip pain.
- **Osteochondromas** are reported in up to 90% of individuals, with the proximal medial tibia the most common location.
- **Enchondromas**, a benign tumor originating in cartilaginous tissue, have been described in several individuals [Tabas et al 1993, Rafati et al 2016]; the prevalence is unknown.

Fractures. Individuals with FOP are at increased risk for fractures of both normotropic and heterotopic bone because of the increased risk for falls, immobility, and corticosteroid-related osteopenia. Fractures in individuals with FOP usually heal with minimal heterotopic bone formation. Open reduction and internal fixation can lead to rapid onset of heterotopic ossification and is not recommended.

Hearing loss. Conductive hearing loss is present in 50% of individuals with FOP and may be slowly progressive. Onset is usually in childhood and may result from middle ear ossification. In some individuals, a sensorineural component may be present. Acute hearing loss is not usually associated with FOP and should prompt evaluation for other causes.

Renal stones. Individuals with FOP have a threefold increased risk of renal stones, which may be due to a combination of immobilization coupled with increased bone turnover. There has been no comprehensive study of stone composition in individuals with FOP.

Lymphedema may occur with flare-ups affecting the limbs. This may be acute, subacute, or chronic. In some individuals, underlying deep vein thrombosis may be present.

Genotype-Phenotype Correlations

The c.617G>A (p.Arg206His) pathogenic variant is associated with the classic FOP phenotype, including bilateral hallux valgus malformations and early-onset heterotopic ossification [Kaplan et al 2009].

Specific gain-of-function variants at amino acid residue 328 (p.Gly328Arg [c.982G>A and c.982G>C], p.Gly328Trp [c.982G>T], and p.Gly328Glu [c.983G>A]) have been associated with a characteristic phenotype that includes limb reduction defects, which may be misdiagnosed as an amniotic band defect or a brachydactyly syndrome, most commonly brachydactyly type B [Kaplan et al 2009].

Penetrance

The penetrance of gain-of-function variants in *ACVRI* is estimated to be near complete; there are no reported individuals with nonpenetrance [Shore et al 2006b]. Among reported individuals with the most common pathogenic variant (c.617G>A [p.Arg206His]), none are unaffected.

Nomenclature

In the 2023 revision of the Nosology of Genetic Skeletal Disorders [Unger et al 2023], FOP is referred to as *ACVR1*-related fibrodysplasia ossificans progressiva and is included in the disorganized development of skeletal components group.

Prevalence

Based on studies in French [Baujat et al 2017] and British [Connor & Evans 1982] populations, the prevalence of FOP is estimated at one in one million (0.6-1.36:1,000,000). Individuals with FOP have been reported in diverse populations, and no racial, ethnic, sex, or geographic predisposition has been identified.

Genetically Related (Allelic) Disorders

No phenotypes other than those discussed in this *GeneReview* are known to be associated with germline pathogenic variants in *ACVR1*.

Differential Diagnosis

The diagnosis of fibrodysplasia ossificans progressiva (FOP) is often missed, due in part to the rarity of the condition. Nearly 90% of individuals with FOP initially receive a misdiagnosis, with two thirds undergoing unnecessary and potentially dangerous procedures that lead to permanent harm and lifelong disability in as many as 50% [Kitterman et al 2005].

Disorders that may present with clinical features similar to those of FOP are summarized in Table 3.

Table 3. Genes of Interest in the Differential Diagnosis of Fibrodysplasia Ossificans Progressiva

Gene(s)	Disorder	MOI	Clinical Features of Differential Diagnosis Disorder	
			Overlapping w/FOP	Distinguishing from FOP
<i>EXT1</i> <i>EXT2</i>	Hereditary multiple osteochondromas	AD	Multiple osteochondromas arising from growth plate in juxtaphyseal region of long bones or from surface of flat bones	<ul style="list-style-type: none"> No hallux malformations No heterotopic ossification
<i>GNAS</i>	Progressive osseous heteroplasia (See Disorders of <i>GNAS</i> Inactivation.)	AD ¹	Extensive bone formation (episodic & cumulative) w/in soft connective tissues	<ul style="list-style-type: none"> No hallux malformations or inflammatory soft-tissue swellings Individuals w/POH typically develop ossification w/in superficial dermal layer of the skin (which is unaffected in FOP. Predominance of membranous rather than endochondral bone formation
<i>PTPN11</i>	Metachondromatosis (OMIM 156250)	AD	Osteochondromas & enchondromas	<ul style="list-style-type: none"> No hallux malformations No heterotopic ossification
<i>ROR2</i>	Brachydactyly type B1 (OMIM 113000)	AD	Distal limb (terminal) reduction-type defects w/brachydactyly	No heterotopic ossification

AD = autosomal dominant; FOP = fibrodysplasia ossificans progressiva; MOI = mode of inheritance; POH = progressive osseous heteroplasia

1. [Disorders of *GNAS* inactivation](#) are inherited in an autosomal dominant manner, with the specific phenotype determined by the parental origin of the defective allele.

Disorders to consider in individuals presenting with an isolated clinical feature characteristic of FOP [Kaplan et al 2008]:

- **Hallux malformations** may represent isolated congenital malformations (e.g., isolated brachydactyly) or juvenile bunions.
- **Tumor-like swellings** may be associated with sarcoma, desmoid tumor, aggressive juvenile fibromatosis, or lymphedema.

Management

Evaluations Following Initial Diagnosis

To establish the extent of disease and needs in an individual diagnosed with fibrodysplasia ossificans progressiva (FOP), the evaluations summarized in Table 4 (if not performed as part of the evaluation that led to the diagnosis) are recommended.

Table 4. Recommended Evaluations Following Initial Diagnosis in Individuals with Fibrodysplasia Ossificans Progressiva

System/Concern	Evaluation	Comment
Overall	Clinical staging based on published criteria (See Table 5.)	
Hallux malformations	Functional assessment w/orthopedist &/or physiotherapist	Rarely requires intervention
Heterotopic ossification	Clinical assessment of extent of heterotopic ossification & impact on function	Avoid elective medical, surgical, & dental procedures.
Thoracic insufficiency syndrome	Consider pulmonary & sleep studies	If clinical concern for mechanical respiratory insufficiency
Painful, recurrent soft-tissue swelling	History & physical exam for areas of soft-tissue swelling	
Other	Consultation w/clinical geneticist &/or genetic counselor	

Note: Further evaluation may be indicated for participation in clinical trials.

Table 5. Clinical Staging of Fibrodysplasia Ossificans Progressiva

Feature	Clinical Stage				
	Early/Mild	Moderate	Late/Severe	Profound	End Stage
History of flare-ups	None; or if present, limited to scalp, neck, or back	Mostly limited to axial regions & upper limbs	In any location	In any location	In any location
Body regions affected	Neck, back, upper limbs	Neck, back, chest, upper & lower limbs	Neck, back, chest, upper & lower limbs, jaw	Neck, back, chest, upper & lower limbs, jaw & distal limbs (wrists & ankles)	Ankyloses of most or all joints
Thoracic insufficiency (TI)		Limited chest expansion	Rigid chest wall, no chest expansion, diaphragmatic breathing	Symptomatic TI syndrome (pulmonary hypertension & right-sided heart failure)	Symptomatic TI syndrome (pulmonary hypertension & right-sided heart failure)

Table 5. continued from previous page.

Feature	Clinical Stage				
	Early/Mild	Moderate	Late/Severe	Profound	End Stage
Other complications				Pneumonia, pressure ulcers	Recurrent respiratory infections
ADL	No or minimal assistance required due to mild joint limitations or physical delay in developmental milestones	Some assistance required	Assistance needed for most activities	Dependent for all ADL	Dependent for all ADL
Ambulation	Unaffected or cannot evaluate due to very young age	Walks; may use wheelchair in extenuating circumstances (e.g., long distances)	Walks w/assistive device &/or uses wheelchair	Wheelchair bound	Mostly bed bound
CAJIS	≤4	5-18	19-24	≥24	≥28

Adapted from Pignolo & Kaplan [2018]

ADL = activities of daily living; CAJIS = cumulative analog joint involvement scale (for FOP)

1. See Kaplan et al [2017]

Treatment of Manifestations

Guidelines for the management of individuals with FOP have been developed by a multidisciplinary team of experts [Kaplan et al 2019].

Targeted Therapy

In GeneReviews, a targeted therapy is one that addresses the specific underlying mechanism of disease causation (regardless of whether the therapy is significantly efficacious for one or more manifestation of the genetic condition); would otherwise not be considered without knowledge of the underlying genetic cause of the condition; or could lead to a cure. —ED

Table 6. Fibrodysplasia Ossificans Progressiva: Targeted Therapy

Treatment Class	Mechanism of Action	Specific Drug	Dosage
Retinoid	RAR gamma agonist that reduces BMP signaling	Palovarotene	<ul style="list-style-type: none"> 5 mg orally 1x/day Adjust dose as needed for younger persons & flare-ups.

BMP = bone morphogenic protein; RAR = retinoic acid receptor

Palovarotene (Sohonos®) has been approved by the US FDA for treatment of FOP in adults and children (females age ≥8 years and males age ≥10 years). Retinoic acid receptor (RAR) gamma agonists potently downregulate the bone morphogenic protein (BMP) signaling pathway and activate the retinoid signaling pathway, inhibiting chondrogenesis and heterotopic ossification [Pignolo et al 2023].

- A negative pregnancy test is required before initiating treatment due to fetal toxicity associated with retinoids.
- Although there is evidence for efficacy of palovarotene in reducing new heterotopic ossification in FOP, there is a high risk of premature physal closure in skeletally immature individuals. Thus, palovarotene has

not been FDA approved for females age <8 years and males age <10 years, the age at which approximately 80% of bone maturation has been reached (see www.fda.gov).

- Dosage for children is based on age and weight, with modified/increased dose in the event of FOP flare-up (see Table 7). See manufacturer's prescribing information [here](#) (pdf).

Table 7. Fibrodysplasia Ossificans Progressiva: Recommended Palovarotene Dose

Proband Sex & Age	Proband Weight	Daily Oral Dose	Adjusted Daily Oral Dose for FOP Flare-ups
Females age 8-13 yrs & males age 10-13 yrs	10-19.9 kg	2.5 mg	10 mg daily for weeks 1-4; then 5 mg daily for weeks 5-12
	20-39.9 kg	3 mg	12.5 mg daily for weeks 1-4; then 6 mg daily for weeks 5-12
	30-59.9 kg	4 mg	15 mg daily for weeks 1-4; then 7.5 mg daily for weeks 5-12
	≥60 kg	5 mg	20 mg daily for weeks 1-4; then 10 mg daily for weeks 5-12
Females & males age ≥14 yrs	Any weight	5 mg	20 mg daily for weeks 1-4; then 10 mg daily for weeks 5-12

Flare-up dosing

- Initiate adjusted daily oral dose with first manifestation of FOP flare-up or high-risk event likely to lead to an FOP flare-up (e.g., surgery, intramuscular immunization; mandibular blocks for dental procedures; muscle fatigue; blunt muscle trauma from bumps, bruises, or falls; or influenza-like viral illnesses).

Symptoms of FOP flare-up include, but are not limited to, localized pain, soft-tissue swelling/inflammation, redness, warmth, decreased joint range of motion, and stiffness.

- Complete 12 weeks of adjusted daily oral dose for FOP flare-up even if symptoms resolve earlier; then return to standard daily oral dose for age and weight.
 - If original flare-up site worsens or another flare-up starts at a new location during flare-up treatment, restart 12-week flare-up dosing with the weeks 1-4 dose.
 - If flare-up symptoms have not resolved after 12 weeks of adjusted daily oral dose, extend weeks 5-12 flare-up dose in four-week intervals, and continue until flare-up symptoms resolve.
 - If new flare-up symptoms occur after standard daily dosing is resumed, restart flare-up dosing.
- Reduce daily oral dose in those with adverse reactions to palovarotene and for coadministration of moderate CYP3A4 inhibitors. Avoid coadministration with strong CYP3A4 inhibitors and moderate or strong CYP3A4 inducers.
- No dosage adjustment is necessary for individuals with impaired kidney function or mild liver impairment. Use of palovarotene in individuals with moderate or severe liver impairment is not recommended.
- Refer to the product information for adverse effects (including dose adjustments) and precautions during therapy.

Supportive Care

Avoidance of soft-tissue injury and muscle damage to prevent inflammatory soft-tissue swellings and heterotopic ossification is the hallmark of FOP management [Kaplan et al 2019]. Supportive care to improve quality of life, maximize function, and reduce complications is recommended. This ideally involves multidisciplinary care by specialists in relevant fields (see Table 8).

Table 8. Treatment of Manifestations in Individuals with Fibrodysplasia Ossificans Progressiva

Manifestation/Concern	Treatment	Considerations/Other
Heterotopic ossification	Targeted therapy (See Tables 6 & 7.)	
Prevention of soft-tissue & muscle injury	Avoid intramuscular injections.	Routine DTP vaccinations are particularly harmful.
	Avoid arterial punctures.	Routine venipuncture poses minimal risk.
	Biopsies of lesions are never indicated.	Biopsies are likely to cause heterotopic ossification.
	Precautions during dental care	<ul style="list-style-type: none"> • Avoid overstretching of jaw. • Care w/local anesthesia
Fall-related injuries	Fall prevention	<ul style="list-style-type: none"> • Modification of activity • Improved household safety (e.g., install handrails, secure loose carpeting, remove objects from walkways, eliminate uneven flooring.) • Use of ambulatory devices
	Reduce sequelae of falls	Use of protective headgear
	Treatment following a fall	<ul style="list-style-type: none"> • Prompt medical attention • Consider head & neck injuries to be serious until proven otherwise. • Consider prophylactic corticosteroid use.
Feeding difficulties due to jaw ankylosis when heterotopic ossification affects jaw region	Referral to dietician to consider supplemental intake or modified food consistency	
Dental care	<ul style="list-style-type: none"> • Preventative dental care from a young age • Consult FOP expert prior to dental procedures. 	<ul style="list-style-type: none"> • Dental care may be affected by spontaneous or post-traumatic jaw ankylosis. • Consider corticosteroids for prophylaxis prior to dental & surgical procedures.
Orthodontic concerns	Orthodontic treatment by practitioner w/ experience w/FOP	
Requirement for anesthesia	Consult w/expert anesthetist w/experience w/FOP prior to elective anesthesia.	<ul style="list-style-type: none"> • If general anesthesia is required, an awake intubation by nasotracheal fiber-optic technique should be performed because of neck malformations, jaw ankylosis, sensitive airway, & risk of an obstructing neck flare-up. • Highly skilled FOP-aware anesthesiologists should be present for all elective intubations.
Mechanical respiratory difficulties incl thoracic insufficiency syndrome	<ul style="list-style-type: none"> • Singing, swimming, incentive spirometry • Positive pressure ventilation when indicated 	<ul style="list-style-type: none"> • Avoid respiratory infections. • Consider subcutaneous vaccination for influenza & pneumococcus in the proband. ¹ • Recommend pertussis & influenza vaccination in family members. ² • Avoid supplemental oxygen, which can suppress respiratory drive.

Table 8. continued from previous page.

Manifestation/Concern	Treatment	Considerations/Other
Painful, recurrent soft-tissue swelling (flare-ups)	<ul style="list-style-type: none"> • NSAIDs or COX-2 inhibitors (oral or topical) • Other anti-inflammatory medications including mast cell stabilizers, leukotriene inhibitors • Consider corticosteroids, particularly for flare-ups affecting the submandibular region or jaw, major joints, & after significant soft-tissue trauma.¹ • Consider oral corticosteroids for prophylaxis prior to dental & surgical procedures.¹ 	<ul style="list-style-type: none"> • Consider prophylactic treatment to prevent gastrointestinal complications due to NSAIDs or COX-2 inhibitors. • Avoid narcotic analgesia if possible. • No definitive evidence for use of bisphosphonates or imatinib
Scalp nodules	No treatment required	Usually spontaneously regress
Scoliosis	Conservative management	Avoid traditional operative approaches.
Corticosteroid-induced osteopenia	Consider bisphosphonates according to standard treatment protocols	Bisphosphonates may play role in managing soft-tissue swellings. ¹
Fractures	Consult w/FOP expert	<ul style="list-style-type: none"> • Fractures usually heal w/minimal heterotopic bone formation. • Avoid open reduction & internal fixation, which can precipitate heterotopic ossification.
Conductive hearing impairment	Hearing aids & appliances	
Renal stones	<ul style="list-style-type: none"> • Encourage fluid intake (1.5-2 L/day). • Avoid high-protein & high-salt diets. 	
Problems w/ADL	OT	
Mobility issues	Warm water hydrotherapy	Avoid passive joint movement.
Lymphedema	<ul style="list-style-type: none"> • Elevate legs during sleep & while recumbent. • DVT prophylaxis • Supportive stockings while avoiding traumatic compression 	
Depression	Psychological support	

ADL = activities of daily living; DVT = deep vein thrombosis; NSAID = nonsteroidal anti-inflammatory drug; OT = occupational therapy

1. See Kaplan et al [2019].

2. Anti-influenza medication (oseltamivir) at first sign of influenza-like illness, while contacting medical practitioner

Note: Treatments for which no definitive evidence supports their use in FOP include chemotherapy, radiotherapy, bone marrow transplantation, and the chronic use of antiangiogenic agents, calcium binders, colchicine, fluoroquinolone antibiotics, propranolol, mineralization inhibitors, PPAR-gamma antagonists, and TNF- α inhibitors [Kaplan et al 2019].

Surveillance

Table 9. Recommended Surveillance for Individuals with Fibrodysplasia Ossificans Progressiva

System/Concern	Evaluation	Frequency
Musculoskeletal	<ul style="list-style-type: none"> Clinical eval w/orthopedist &/or clinical geneticist w/experience in managing FOP Careful eval for scoliosis, which may be progressive 	At least annually; more frequently when clinically indicated
Feeding issues	<ul style="list-style-type: none"> Anthropometric assessment Nutrition eval to monitor weight & caloric intake Clinical history & physical exam for jaw ankylosis 	Annually
Mechanical respiratory difficulties, incl thoracic insufficiency syndrome	<ul style="list-style-type: none"> Clinical history & physical exam for signs/symptoms of respiratory disease Pulmonary assessments & sleep assessments Echocardiogram 	<ul style="list-style-type: none"> Baseline pulmonary function assessment, sleep assessments, & echocardiogram before age 10 yrs (earlier if indicated) Annual clinical eval w/investigations as clinically indicated to guide specific respiratory therapies, incl positive pressure ventilation
Fracture risk	<ul style="list-style-type: none"> If corticosteroid treatment has been extensive, consider eval for corticosteroid-induced osteopenia/osteoporosis. Eval for fall risk 	Annually & as clinically indicated
Hearing loss	Audiology assessment	Every 12-24 mos
Nephrocalcinosis	Clinical assessment for signs/symptoms of nephrocalcinosis	Annually w/additional investigations as clinically indicated according to signs/symptoms
Gastrointestinal	Clinical assessment for signs/symptoms of gastric complications due to NSAID & corticosteroid management	Annually & as clinically indicated
Pressure sores	Eval of skin integrity	At each clinical visit
Oral health	Age-appropriate dental exam	Every 6 mos
Lymphedema	Doppler ultrasound if underlying DVT suspected	As clinically indicated

Based on Kaplan et al [2019]

DVT = deep vein thrombosis; NSAID = nonsteroidal anti-inflammatory drug

Agents/Circumstances to Avoid

It is imperative that iatrogenic harm is limited by avoiding procedures that predispose to soft-tissue injury, including intramuscular injections such as vaccinations, dental procedures, procedures related to anesthesia, biopsies, removal of heterotopic bone, and all nonemergent surgical procedures [Kaplan et al 2019].

Other activities to avoid include soft-tissue injuries, contact sports, overstretching of soft tissues, muscle fatigue, and passive range of motion (caution is required during treatment with physical therapists) [Kaplan et al 2019].

Falls should be actively avoided. Protective headwear should be considered for children who have upper limb involvement to prevent fall-induced head injury. Mobility aids may be effective in reducing falls in all age groups [Kaplan et al 2019].

In individuals with thoracic insufficiency syndrome, avoid supplemental oxygen, which can suppress respiratory drive.

Administration of vaccinations must be carefully managed in individuals with FOP. Detailed guidelines are available [Kaplan et al 2019] (see [pdf](#)). In brief, intramuscular vaccinations and all diphtheria-tetanus-pertussis (DTP) type vaccinations should be avoided. When the benefit outweighs the risk, subcutaneous vaccinations may be given at least six to eight weeks following recovery from soft-tissue flare-ups. Vaccinations to prevent respiratory disease (influenza, pneumococcal) are particularly important, and family members of individuals with FOP should receive influenza and pertussis vaccinations.

Evaluation of Relatives at Risk

It may be appropriate to clarify the genetic status of apparently asymptomatic young sibs of an affected individual in order to identify individuals at risk of iatrogenic harm (e.g., intramuscular injections) and other sources of trauma that may precipitate heterotopic ossification.

Note: For adult at-risk family members of a proband with classic FOP, molecular genetic testing in the absence of supportive physical examination findings (i.e., hallux deformity and signs of heterotopic ossification) is not usually required. However, for the evaluation of adult family members of a proband with atypical FOP, molecular genetic testing is recommended because manifestations of FOP may not be clinically apparent on physical examination.

See Genetic Counseling for issues related to testing of at-risk relatives for genetic counseling purposes.

Pregnancy Management

It is not known whether women with FOP have impaired fertility. Pregnancy in women with FOP is uncommon, as the disease manifestations at reproductive age limit reproductive potential. FOP poses major life-threatening risks to mother and fetus because of potential mechanical restrictions secondary to heterotopic ossification affecting the pelvis and surrounding regions, as well as breathing difficulties in later pregnancy secondary to restrictive chest wall disease. There is an increased risk of thromboembolism exacerbated by immobility. Ideally, pregnancy in a woman with FOP should be provided at a high-risk pregnancy center and follow established guidelines for the management of pregnancy in women with FOP (see Kaplan et al [2019]).

See [MotherToBaby](#) for further information on medication use during pregnancy.

Therapies Under Investigation

Research to develop treatments for FOP has focused on targeted inhibition of the ACVR1 receptor, ACVR1 ligands, BMP pathway signaling, pre-osseous chondrogenic heterotopic ossification, and inflammatory triggers of disease activity.

REGN2477 is an antibody that binds to activin A and blocks its activity. By binding and blocking activin A, REGN2477 may prevent the formation and stop the growth of heterotopic ossification in individuals with FOP. REGN2477 is currently in Phase II clinical trials in individuals older than age 18 years.

Sirolimus is an mTOR inhibitor that may reduce heterotopic ossification. Sirolimus is currently in Phase II clinical trials in individuals older than age six years.

Several other agents are currently undergoing safety and tolerability assessment in Phase I clinical trials. Further information on therapies under investigation is available in Kaplan et al [2019].

Search [ClinicalTrials.gov](#) in the US and [EU Clinical Trials Register](#) in Europe for further information on clinical studies for FOP.

Genetic Counseling

Genetic counseling is the process of providing individuals and families with information on the nature, mode(s) of inheritance, and implications of genetic disorders to help them make informed medical and personal decisions. The following section deals with genetic risk assessment and the use of family history and genetic testing to clarify genetic status for family members; it is not meant to address all personal, cultural, or ethical issues that may arise or to substitute for consultation with a genetics professional. —ED.

Mode of Inheritance

Fibrodysplasia ossificans progressiva (FOP) is inherited in an autosomal dominant manner.

Risk to Family Members

Parents of a proband

- Most individuals diagnosed with FOP have the disorder as the result of a *de novo* *ACVR1* pathogenic variant.
- Rarely, an individual diagnosed with FOP has an affected parent.
- Molecular genetic testing is recommended for the parents of a proband with an apparent *de novo* pathogenic variant in order to confirm the genetic status of the parents and to allow reliable recurrence risk counseling. Note: Physical examination of both parents of a proband with the *ACVR1* c.617G>A (p.Arg206His) pathogenic variant and classic FOP can be used to exclude a clinical diagnosis of FOP. In these families, confirmatory genetic testing of the parents is not required for reliable recurrence risk assessment.
- If the pathogenic variant found in the proband cannot be detected in the leukocyte DNA of either parent, the proband most likely has a *de novo* pathogenic variant. Another possible explanation is germline mosaicism in a parent.* Presumed germline mosaicism was reported in a family with sib recurrence [Janoff et al 1996].
* Misattributed parentage can also be explored as an alternative explanation for an apparent *de novo* pathogenic variant.
- The family history of some individuals diagnosed with atypical or non-classic FOP may appear to be negative because of failure to recognize the disorder in other family members. Therefore, an apparently negative family history cannot be confirmed unless molecular genetic testing has been performed on the parents of the proband.
- Note: If the parent is the individual in whom the pathogenic variant first occurred, the parent may have somatic (and germline) mosaicism for the variant and may be mildly/minimally affected. Possible parental mosaicism was reported in the mildly affected father (who had minimal evidence of heterotopic ossification without hallux malformation) of a daughter with classic heterotropic ossification and hallux malformation. The daughter was heterozygous for the common c.617G>A (p.Arg206His) pathogenic variant, while the pathogenic variant was not detected in the father (the father could not be further tested for suspected somatic/germline mosaicism as he was deceased) [Shore et al 2006b].

Sibs of a proband. The risk to the sibs of the proband depends on the genetic status of the proband's parents:

- If a parent of the proband is affected and/or is known to have the pathogenic variant identified in the proband, the risk to the sibs is 50%. The penetrance of FOP is estimated to be near complete with intrafamilial clinical variability.

- If the proband has a known *ACVR1* pathogenic variant that cannot be detected in the leukocyte DNA of either parent, the recurrence risk to sibs is slightly greater than that of the general population because of the possibility of parental germline mosaicism [Janoff et al 1996].
- If the parents have not been tested for the *ACVR1* pathogenic variant but are clinically unaffected, the risk to the sibs of a proband appears to be low. However, sibs of a proband with clinically unaffected parents are still presumed to be at increased risk for FOP because of the possibility of parental germline mosaicism or, if the proband has atypical FOP, the absence of clinical manifestations in a heterozygous parent.

Offspring of a proband. Each child of an individual with FOP has a 50% chance of inheriting the *ACVR1* pathogenic variant; as the penetrance is estimated to be near complete, a child who has inherited a gain-of-function *ACVR1* variant is expected to develop features of FOP.

Other family members. The risk to other family members depends on the genetic status of the proband's parents: if a parent has the *ACVR1* pathogenic variant, the parent's family members are at risk.

Related Genetic Counseling Issues

See Management, Evaluation of Relatives at Risk for information on evaluating at-risk relatives for the purpose of early diagnosis and treatment.

Family planning

- The optimal time for determination of genetic risk and discussion of the availability of prenatal/preimplantation genetic testing is before pregnancy.
- It is appropriate to offer genetic counseling (including discussion of potential risks to offspring and reproductive options) to young adults who are affected or at risk.

Prenatal Testing and Preimplantation Genetic Testing

Once the *ACVR1* pathogenic variant has been identified in an affected family member, prenatal and preimplantation genetic testing are possible.

Differences in perspective may exist among medical professionals and within families regarding the use of prenatal testing. While most centers would consider use of prenatal testing to be a personal decision, discussion of these issues may be helpful.

Resources

GeneReviews staff has selected the following disease-specific and/or umbrella support organizations and/or registries for the benefit of individuals with this disorder and their families. GeneReviews is not responsible for the information provided by other organizations. For information on selection criteria, click [here](#).

- **International Clinical Council on Fibrodysplasia Ossificans Progressiva**
[FOP Doctors and Specialists](#)
- **International Fibrodysplasia Ossificans Progressiva Association (IFOPA)**
PO Box 196217
Winter Springs FL 32719-6217
Phone: 407-365-4194
Fax: 407-365-3213
Email: together@ifopa.org
www.ifopa.org

- **National Library of Medicine Genetics Home Reference**
Fibrodysplasia ossificans progressiva
- **FOP Patient Registry**
Phone: 866-761-0145
Email: info@fopregistry.org
www.fopregistry.org

Molecular Genetics

Information in the Molecular Genetics and OMIM tables may differ from that elsewhere in the GeneReview: tables may contain more recent information. —ED.

Table A. Fibrodysplasia Ossificans Progressiva: Genes and Databases

Gene	Chromosome Locus	Protein	Locus-Specific Databases	HGMD	ClinVar
ACVRI	2q24.1	Activin receptor type-1	ACVRI database	ACVRI	ACVRI

Data are compiled from the following standard references: gene from [HGNC](#); chromosome locus from [OMIM](#); protein from [UniProt](#). For a description of databases (Locus Specific, HGMD, ClinVar) to which links are provided, click [here](#).

Table B. OMIM Entries for Fibrodysplasia Ossificans Progressiva ([View All in OMIM](#))

102576	ACTIVIN A RECEPTOR, TYPE I; ACVRI
135100	FIBRODYSPLASIA OSSIFICANS PROGRESSIVA; FOP

Molecular Pathogenesis

ACVRI encodes ACVRI, a transmembrane serine/threonine kinase. All individuals with FOP have overactive bone morphogenic protein (BMP) signaling mediated by ACVRI. Disease-causing variants cause a conformational change of the receptor that alters its sensitivity and activity, resulting in induced BMP signaling in a BMP-independent and BMP-responsive manner to activate downstream signaling. In contrast to mouse models of BMP-pathway overactivation, which are embryonic-lethal, disease-causing variants in *ACVRI* are more mildly activating, which may explain its compatibility with life [Shore & Kaplan 2010].

Mechanism of disease causation. Gain of function. To date, only missense variants in the GS-rich and protein kinase functional domains have been described in individuals with FOP, suggesting a mechanism of action involving altered protein function and BMP pathway activation, rather than a loss-of-function mechanism [Kaplan et al 2009, Shore & Kaplan 2010].

Table 10. Notable *ACVRI* Pathogenic Variants

Reference Sequences	DNA Nucleotide Change	Predicted Protein Change	Comment [Reference]
NM_001105.4 NP_001096.1	c.617G>A	p.Arg206His	The most common pathogenic variant identified ¹
	c.982G>A	p.Gly328Arg	Specific gain-of-function variants at p.Gly328 are assoc w/characteristic phenotype (see Genotype-Phenotype Correlations) [Kaplan et al 2009].
	c.982G>C		
	c.982G>T	p.Gly328Trp	
	c.983G>A	p.Gly328Glu	

Variants listed in the table have been provided by the authors. *GeneReviews* staff have not independently verified the classification of variants.

GeneReviews follows the standard naming conventions of the Human Genome Variation Society (varnomen.hgvs.org). See [Quick Reference](#) for an explanation of nomenclature.

1. Shore et al [2006b]

Cancer and Benign Tumors

Somatic gain-of-function variants in *ACVRI* have been identified in 20%-25% of diffuse intrinsic pontine gliomas (DIPG), with a wider variant spectrum than that seen in FOP. There is no reported increased incidence of DIPG in individuals with FOP [Han et al 2018].

Chapter Notes

Revision History

- 23 May 2024 (sw) Revision: added Targeted Therapy section (palovarotene)
- 11 May 2023 (sw) Revision: "ACVRI-Related Fibrodysplasia Ossificans Progressiva" added as a synonym; Nosology of Genetic Skeletal Disorders: 2023 Revision [Unger et al 2023] added to Nomenclature
- 11 June 2020 (me) Review posted live
- 19 February 2020 (la) Original submission

References

Published Guidelines / Consensus Statements

Kaplan FS, Al Mukaddam M, Baujat G, Brown M, Cali A, Cho T-J, Crowe C, De Cunto C, Delai P, Diecidue R, Di Rocco M, Eekhoff EMW, Friedman C, Grunwald Z, Haga N, Hsiao E, Keen R, Kitterman J, Levy C, Morhart R, Netelenbos C, Scott C, Shore EM, Zasloff M, Zhang K, Pignolo RJ. The medical management of fibrodysplasia ossificans progressiva: current treatment considerations. *Proc Intl Clin Council FOP*. 2019;1:1-111. Available [online](#). Accessed 5-2-23.

Literature Cited

Baujat G, Choquet R, Bouee S, Jeanbat V, Courouve L, Ruel A, Michot C, Le Quan Sang KH, Lapidus D, Messiaen C, Landais P, Cormier-Daire V. Prevalence of fibrodysplasia ossificans progressiva (FOP) in France: an estimate based on a record linkage of two national databases. *Orphanet J Rare Dis*. 2017;12:123. PubMed PMID: 28666455.

Connor JM, Evans DA. Genetic aspects of fibrodysplasia ossificans progressiva. *J Med Genet*. 1982;19:35-9. PubMed PMID: 7069743.

- Han HJ, Jain P, Resnick AC. Shared ACVR1 mutations in FOP and DIPG: opportunities and challenges in extending biological and clinical implications across rare diseases. *Bone*. 2018;109:91–100. PubMed PMID: 28780023.
- Janoff HB, Muenke M, Johnson LO, Rosenberg A, Shore EM, Okereke E, Zasloff M, Kaplan FS. Fibrodysplasia ossificans progressiva in two half-sisters: evidence for maternal mosaicism. *Am J Med Genet*. 1996;61:320–4. PubMed PMID: 8834042.
- Kaplan FS, Al Mukaddam M, Baujat G, Brown M, Cali A, Cho T-J, Crowe C, De Cunto C, Delai P, Diecidue R, Di Rocco M, Eekhoff EMW, Friedman C, Grunwald Z, Haga N, Hsiao E, Keen R, Kitterman J, Levy C, Morhart R, Netelenbos C, Scott C, Shore EM, Zasloff M, Zhang K, Pignolo RJ. The medical management of fibrodysplasia ossificans progressiva: current treatment considerations. *Proc Intl Clin Council FOP*. 2019;1:1-111. Available online. Accessed 5-4-23.
- Kaplan FS, Al Mukaddam M, Pignolo RJ. A cumulative analogue joint involvement scale (CAJIS) for fibrodysplasia ossificans progressiva (FOP). *Bone*. 2017;101:123–8. PubMed PMID: 28465250.
- Kaplan FS, Xu M, Glaser DL, Collins F, Connor M, Kitterman J, Sillence D, Zackai E, Ravitsky V, Zasloff M, Ganguly A, Shore EM. Early diagnosis of fibrodysplasia ossificans progressiva. *Pediatrics*. 2008;121:e1295–300. PubMed PMID: 18450872.
- Kaplan FS, Xu M, Seemann P, Connor JM, Glaser DL, Carroll L, Delai P, Fastnacht-Urban E, Forman SJ, Gillissen-Kaesbach G, Hoover-Fong J, Koster B, Pauli RM, Reardon W, Zaidi SA, Zasloff M, Morhart R, Mundlos S, Groppe J, Shore EM. Classic and atypical fibrodysplasia ossificans progressiva (FOP) phenotypes are caused by mutations in the bone morphogenetic protein (BMP) type I receptor ACVR1. *Hum Mutat*. 2009;30:379–90. PubMed PMID: 19085907.
- Kitterman JA, Kantanie S, Rocke DM, Kaplan FS. Iatrogenic harm caused by diagnostic errors in fibrodysplasia ossificans progressiva. *Pediatrics*. 2005;116:e654–61. PubMed PMID: 16230464.
- Maffei C, Rypens F, Thiffault I, Dube J, Laberge AM, Lemyre E. Fibrodysplasia ossificans progressiva: bilateral hallux valgus on ultrasound a clue for the first prenatal diagnosis for this condition-clinical report and review of the literature. *Prenat Diagn*. 2015;35:305–7. PubMed PMID: 25346098.
- Pignolo RJ, Bedford-Gay C, Liljestrom M, Durbin-Johnson BP, Shore EM, Rocke DM, Kaplan FS. The natural history of flare-ups in fibrodysplasia ossificans progressiva (FOP): a comprehensive global assessment. *J Bone Miner Res*. 2016;31:650–6. PubMed PMID: 27025942.
- Pignolo RJ, Hsiao EC, Al Mukaddam M, Baujat G, Berglund SK, Brown MA, Cheung AM, De Cunto C, Delai P, Haga N, Kannu P, Keen R, Le Quan Sang KH, Mancilla EE, Marino R, Strahs A, Kaplan FS. Reduction of new heterotopic ossification (HO) in the open-label, Phase 3 MOVE trial of palovarotene for fibrodysplasia ossificans progressiva (FOP). *J Bone Miner Res*. 2023;38:381-94. PubMed PMID: 36583535.
- Pignolo RJ, Kaplan FS. Clinical staging of fibrodysplasia ossificans progressiva (FOP). *Bone*. 2018;109:111–4. PubMed PMID: 28943457.
- Piram M, Le Merrer M, Bughin V, De Prost Y, Fraitag S, Bodemer C. Scalp nodules as a presenting sign of fibrodysplasia ossificans progressiva: a register-based study. *J Am Acad Dermatol*. 2011;64:97–101. PubMed PMID: 21055844.
- Rafati M, Mohamadhashem F, Hoseini A, Hoseininasab F, Ghaffari SR. A novel ACVR1 mutation detected by whole exome sequencing in a family with an unusual skeletal dysplasia. *Eur J Med Genet*. 2016;59:330–6. PubMed PMID: 27182040.
- Richards S, Aziz N, Bale S, Bick D, Das S, Gastier-Foster J, Grody WW, Hegde M, Lyon E, Spector E, Voelkerding K, Rehm HL, et al. Standards and guidelines for the interpretation of sequence variants: a joint consensus recommendation of the American College of Medical Genetics and Genomics and the Association for Molecular Pathology. *Genet Med*. 2015;17:405–24. PubMed PMID: 25741868.

- Shore E, Xu M, Connor JM, Kaplan FS. Mutations in the BMP type I receptor ACVR1 in patients with fibrodysplasia ossificans progressiva (FOP). *J Bone Miner Res.* 2006a;21:S75.
- Shore EM, Kaplan FS. Insights from a rare genetic disorder of extra-skeletal bone formation, fibrodysplasia ossificans progressiva (FOP). *Bone.* 2008;43:427–33. PubMed PMID: 18590993.
- Shore EM, Kaplan FS. Inherited human diseases of heterotopic bone formation. *Nat Rev Rheumatol.* 2010;6:518–27. PubMed PMID: 20703219.
- Shore EM, Xu M, Feldman GJ, Fenstermacher DA, Cho TJ, Choi IH, Connor JM, Delai P, Glaser DL, LeMerrer M, Morhart R, Rogers JG, Smith R, Triffitt JT, Urtizberea JA, Zasloff M, Brown MA, Kaplan FS. A recurrent mutation in the BMP type I receptor ACVR1 causes inherited and sporadic fibrodysplasia ossificans progressiva. *Nat Genet.* 2006b;38:525–7. PubMed PMID: 16642017.
- Tabas JA, Zasloff M, Fallon MD, Gannon FH, Cohen RB, Kaplan FS. Enchondroma in a patient with fibrodysplasia ossificans progressiva. *Clin Orthop Relat Res.* 1993;(294):277–80. PubMed PMID: 8358928.
- Towler OW, Shore EM, Kaplan FS. Skeletal malformations and developmental arthropathy in individuals who have fibrodysplasia ossificans progressiva. *Bone.* 2020;130:115116. PubMed PMID: 31655222.
- Unger S, Ferreira CR, Mortier GR, Ali H, Bertola DR, Calder A, Cohn DH, Cormier-Daire V, Girisha KM, Hall C, Krakow D, Makitie O, Mundlos S, Nishimura G, Robertson SP, Savarirayan R, Sillence D, Simon M, Sutton VR, Warman ML, Superti-Furga A. Nosology of genetic skeletal disorders: 2023 revision. *Am J Med Genet A.* 2023;191:1164–209. PubMed PMID: 36779427.
- Zhang W, Zhang K, Song L, Pang J, Ma H, Shore EM, Kaplan FS, Wang P. The phenotype and genotype of fibrodysplasia ossificans progressiva in China: a report of 72 cases. *Bone.* 2013;57:386–91. PubMed PMID: 24051199.

License

GeneReviews® chapters are owned by the University of Washington. Permission is hereby granted to reproduce, distribute, and translate copies of content materials for noncommercial research purposes only, provided that (i) credit for source (<http://www.genereviews.org/>) and copyright (© 1993-2025 University of Washington) are included with each copy; (ii) a link to the original material is provided whenever the material is published elsewhere on the Web; and (iii) reproducers, distributors, and/or translators comply with the [GeneReviews® Copyright Notice and Usage Disclaimer](#). No further modifications are allowed. For clarity, excerpts of GeneReviews chapters for use in lab reports and clinic notes are a permitted use.

For more information, see the [GeneReviews® Copyright Notice and Usage Disclaimer](#).

For questions regarding permissions or whether a specified use is allowed, contact: admasst@uw.edu.